AIS PennHIP

(877) 727-6800 www.antechimagingservices.com

Owner's Copy

PennHIP Report

Referring Veterinarian: Dr Thomas Watts	Clinic Name: Watts Animal Clinic
Email: drtom@netdoor.com	Clinic Address: 2132 Hwy 13 N. Columbia, MS 39429
	Phone: (601) 731-1232
	Fax:(601) 736-1006

Patient Information

Client: Schmidt, Kimberly	Tattoo Num:
Patient Name: Southern Paw's Suzy Q Schmidt of Lomah	Patient ID: Suzy Q
Reg. Name: Southern Paw's Suzy Q Schmidt of Lomah	Registration Num: SS07608001
PennHIP Num: 139587	Microchip Num: 933000120152403
Species: Canine	Breed: GOLDEN RETRIEVER
Date of Birth: 15 Aug 2018	Age: 18 months
Sex: Female	Weight: 70 lbs/31.8 kgs
Date of Study: 18 Feb 2020	Date Submitted: 18 Feb 2020
Date of Report: 20 Feb 2020	

Findings

Distraction Index (DI): Right DI = 0.33, Left DI = 0.33.

Osteoarthritis (OA): **No radiographic evidence of OA for either hip.**

Cavitation/Other Findings: No cavitation present.

Interpretation

Distraction Index (DI): The laxity ranking is based on the hip with the greater laxity (larger DI). In this case the DI used is 0.33.

OA Risk Category: The DI is between 0.31 and 0.49. This patient is at mild risk for hip OA.

Distraction Index Chart:

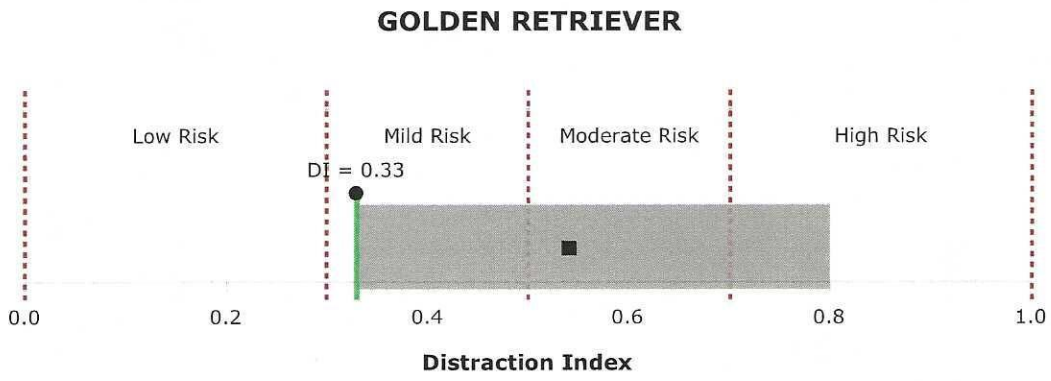

BREED STATISTICS: This interpretation is based on a cross-section of 20749 canine patients of the GOLDEN RETRIEVER breed in the AIS PennHIP database. The gray strip represents the central 90% range of DIs (0.33 - 0.80) for the breed. The breed average DI is 0.54 (solid square). The patient DI is the solid circle (0.33).